

FULL TEXT LINKS



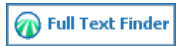

[Ann Phys Rehabil Med](#). 2022 Apr 27;101671. doi: 10.1016/j.rehab.2022.101671.

Online ahead of print.

## End of growth results of an optimised treatment for 40-degree idiopathic scoliosis at age 1: a case report

[Stefano Negrini](#)<sup>1</sup>, [Sabrina Donzelli](#)<sup>2</sup>, [Monia Lusini](#)<sup>2</sup>, [Francesca Di Felice](#)<sup>2</sup>, [Fabio Zaina](#)<sup>2</sup>

Affiliations

PMID: 35489686 DOI: [10.1016/j.rehab.2022.101671](#)

*No abstract available*

**Keywords:** Infantile idiopathic scoliosis; brace; shared-decision conservative treatment.

### Related information

[MedGen](#)

### LinkOut - more resources

Full Text Sources

[ClinicalKey](#)

[Elsevier Science](#)